

NIH Public Access

Author Manuscript

J Natl Compr Canc Netw. Author manuscript; available in PMC 2015 September 01

Published in final edited form as: J Natl Compr Canc Netw. 2014 September ; 12(9): 1255–1262.

Milestones in the Staging, Classification, and Biology of Merkel Cell Carcinoma

Ata S. Moshiri, MD, MPH^{a,b,c,d} and Paul Nghiem, MD, PhD^{a,d,e,f,g}

^aSchool of Medicine, University of Washington, Seattle, Washington
 ^bSchool of Public Health, University of Washington, Seattle, Washington
 ^cInstitute for Translational Health Sciences, University of Washington, Seattle, Washington
 ^dDepartment of Medicine/Dermatology, University of Washington, Seattle, Washington
 ^eDepartment of Pathology, University of Washington, Seattle, Washington
 ^fClinical Research Division, Fred Hutchinson Cancer Research Center, Seattle, Washington
 ^gSeattle Cancer Care Alliance, Seattle, Washington

Abstract

Merkel cell carcinoma (MCC) is an aggressive skin cancer that is causally associated with ultraviolet light exposure and a recently discovered polyomavirus. Before 2010, MCC was staged using any of 5 unique systems in active use. In 2010, a consensus staging system for MCC was adopted worldwide and replaced these systems. This consensus system includes substages that reflect prognostic differences based on whether nodal evaluation was performed by pathologic analysis or clinical assessment alone. MCC-specific disease classification in ICD-9, to be expanded in the upcoming ICD-10, has improved the ability to track and manage this malignancy. Several biomarkers and histopathologic features have been identified that improve understanding of this cancer and may lead to future refinement of the current staging system. In 2008, the Merkel cell polyomavirus was discovered and is now thought to be a critical mechanism of transformation in at least 80% of MCCs. In patients who produce antibodies to the viral T-antigen oncoprotein, the titer increases and decreases with MCC disease burden and can be a clinically useful marker of recurrence. Diverse studies link CD8-positive T-cell function with outcomes in MCC and serve as the rational basis for ongoing trials of therapies to augment cellular immunity. This article reviews basic and translational research insights that will lead to improved staging, prognostic accuracy, and mechanism-based therapy for this often-lethal skin cancer.

Merkel cell carcinoma (MCC), or primary neuroendocrine carcinoma of the skin, is an aggressive cutaneous malignancy with 3 times the disease-specific mortality of melanoma (46% vs 15%).¹ The annual incidence is approximately 1500 cases in the United States and

[©] JNCCN-Journal of the National Comprehensive Cancer Network

Correspondence: Paul Nghiem, MD, PhD, University of Washington, 850 Republican Street, Box 358050, Seattle, WA 98195-8050. pnghiem@uw.edu.

Dr. Moshiri has disclosed that he has no financial interests, arrangements, affiliations, or commercial interests with the manufacturers of any products discussed in this article or their competitors.

has been increasing rapidly in recent years, likely partly because of the increasing prevalence of risk factors (eg, aging population, immunosuppression, cumulative ultraviolet light exposure) and improved detection (eg, cytokeratin 20 staining introduced in the 1990s) (Figure 1).² MCC characteristically presents as a solitary pink or purple nodule (Figure 2) that typically has several of the features summarized in the mnemonic "AEIOU":

Asymptomatic (eg, painless, nonpruritic), Expanding rapidly, Immune suppression, Older than 50 years, and arising on Ultraviolet-exposed, fair skin.³ In 2008, the Merkel cell polyomavirus (MCPyV) was discovered and has been shown to be associated with approximately 80% of MCCs,⁴ thus joining 6 other viruses now known to be either direct or indirect causes of approximately 50 human malignancies.⁵

History of MCC Staging Before 2010

Before 2010, 5 different staging systems were used in the management of MCC (Table 1),^{6–10} all of which were based on data gathered from a relatively small number of patients (70–251 cases) from a limited number of institutions (1–3). Although each adhered to the tissue-node-metastasis (TNM) system, they differed significantly with respect to several characteristics, including the overall number of stages (3 vs 4), size cutoff for the primary tumor (1 vs 2 cm), and number of involved nodes needed to constitute upstaging (any vs >2). These differences generated confusion among patients and providers, and hindered discussion of MCC management. For example, depending on the staging system being used, a 1-cm primary tumor with a single positive lymph node could be staged as II, IIA, or III, whereas a distant metastatic lesion could be III or IV. These issues led to the establishment of a single evidence-based staging system that could clarify the classification and management of MCC.

2010 AJCC 7th Edition Consensus Staging System

In 2010, the AJCC and the Union for International Cancer Control (UICC) adopted the first consensus staging system for MCC.¹¹ The system was based on survival analysis of 5823 MCC cases from the National Cancer Data Base, representing the largest such cohort to date.¹ Analysis of this cohort led to a 4-stage system in which localized disease is distinguished by the primary tumor size (2 cm for stage I vs >2 cm for stage II), any nodal disease is stage III, and distant metastatic disease is stage IV (Table 1). Clinical nodal examination alone has been shown to miss upwards of a third of nodal metastases,¹² and patients who were only staged with clinical nodal examination have poorer survival compared with those whose nodes were found to be negative after pathologic examination, such as with sentinel lymph node biopsy.¹ Based on this significant survival difference, local disease was substaged to reflect whether the draining nodes were evaluated pathologically (IA or IIA) or only clinically via palpation or imaging (IB or IIB). For patients with nodal disease, sub-stages were created based on whether the metastasis was only detected on microscopic evaluation (IIIA), or if the nodal involvement was detectable through clinical or radiologic assessment (IIIB). Like all other cancers, MCC staging is anticipated to undergo revision as part of an 8th edition of the AJCC staging system. Recent developments in the understanding of MCC biology (discussed later) are likely to be integrated into the new staging algorithm.

ICD-9 Codes (209.3X) and Transition to ICD-10 (C4A.X)

The fact that MCC is histologically unique and far more aggressive than typical nonmelanoma skin cancers led not only to its own staging system but also to its independent codes under the International Classification of Diseases and Related Health Problems (ICD) in 2009.¹³ Previously grouped with cancers such as basal cell carcinoma, which is far more common, rarely lethal, and not required to be reported, MCC was frequently not tracked or managed carefully. After a request for dedicated disease codes, 7 ICD-9 codes were assigned to MCC by the Centers for Disease Control and Prevention (CDC) and became active in October 2009.¹³ Implementation of these codes has not only facilitated diagnosis and tracking, but also aided in obtaining insurance approval for disease-appropriate surveillance and management.

ICD-10 represents a major expansion of ICD-9, and will increase the number of codes by roughly 10-fold across all diseases. With respect to MCC diagnosis, the increasing number of codes affords greater specificity for anatomic site, including unique codes for laterality (Table 2). Despite a delay in implementation, health care systems in the United States are expected to continue the transition to ICD-10.

Etiology

Ultraviolet Radiation

Several lines of evidence suggest a strong link between ultraviolet (UV) light exposure and the development of MCC. These include the predilection of MCC for sun-exposed skin, its low incidence among dark-skinned people, and the predominance of UV-induced genetic mutations (eg, $C \rightarrow T$ and $CC \rightarrow TT$ nucleotide transitions) similar to those found in other cutaneous malignancies (eg, squamous cell carcinoma).^{14,15} In addition to UV being a direct carcinogen, UV-mediated immune suppression may facilitate the tumor's evasion of the immune system.¹⁶ Lastly, it has been suggested that UV plays a role in the integration of MCPyV into the host genome and the induction of truncation mutations in the virus thought to be necessary for oncogenesis.⁵

Immune Suppression

Although most patients with MCC have no known immune dysfunction, approximately 8% have some form of profound, chronic immune suppression.³ This is a significant overrepresentation compared with the general population, and suggests an important role for the immune system as a gatekeeper of carcinogenesis for MCC. Immunosuppression in the setting of MCC is most commonly caused by comorbid hematologic malignancy (eg, chronic lymphocytic leukemia [CLL]),¹⁷ HIV/AIDS,¹⁸ and immunosuppressive medications in the setting of advanced autoimmune disease¹⁹ or solid organ transplantation.²⁰

Merkel Cell Polyomavirus

The observation in 2002 that HIV was associated with a 13.4-fold increase in the risk of MCC led to the search for an infectious origin.¹⁸ In 2008, Feng et al⁴ discovered MCPyV, the seventh virus now thought to be either a direct or indirect cause of human malignancy.⁵

MCPyV is currently thought to be associated with approximately 80% of MCCs, although a recent study has suggested this may be an underestimate.²¹ Asymptomatic infection with MCPyV is highly prevalent in the general population (reportedly as high as 80%–90%),²² and is likely transmitted at an early age.²³ Despite its ubiquity, only a small fraction of individuals infected with MCPyV develop MCC.

MCPyV encodes 2 main oncoproteins: large tumor antigen (LT) and small tumor antigen (sT). Both have been shown to be constitutively expressed in MCC, and LT is capable of binding and inactivating the retinoblastoma tumor suppressor protein as one key mechanism of tumorigenesis.²⁴ In vitro studies of MCC cell lines have shown knockdown of these oncoproteins to be sufficient to arrest growth and/or induce cell death.²⁵ These studies suggest that MCPyV-positive MCCs require expression of oncoproteins for survival. Taken together, these findings have led to the current thinking that MCPyV is a major mechanism of transformation in MCC.

Prognosis

Even within a given stage, the clinical course for patients with MCC is often highly variable. For this reason, several groups have attempted to identify clinical and histopathologic biomarkers that can predict outcome independent of stage (Table 3).

Antibodies to MCPyV Capsid Protein and T-Antigen Oncoprotein

Approximately 90% of patients with MCC and 60% of healthy people produce antibodies to the MCPyV capsid protein VP1.²⁶ Titers of these antibodies are stably elevated over time, suggesting that this is likely a marker of prior MCPyV exposure rather than of disease status.²⁷ A study in a cohort of French patients found that higher VP1 titers correlate with significantly improved disease-free survival,²⁸ suggesting that VP1 antibodies may be a measure of immune response to MCC.

In contrast to VP1, antibodies against the viral T-antigen oncoprotein are present in less than 1% of healthy population controls versus approximately half of patients with MCC,²⁷ making these antibodies specific to MCC. Among 20 evaluable patients with MCC, T-antigen antibody titers declined in 10 of 10 patients who remained disease-free after treatment, and increased in 8 of 10 patients who eventually experienced disease progression. In 3 of the patients experiencing disease progression, the increase in T-antigen titer preceded clinical detection of the recurrence.²⁷ These results suggest that serology against MCPyV T antigens may be a useful means of monitoring disease burden in MCC, and this test is clinically available as of 2014 (www.merkelcell.org/sero). A larger validation study has been completed (manuscript in preparation) and will help more accurately determine the role of this biomarker.

Lymphovascular Invasion

Lymphovascular invasion (LVI) by tumor cells may be a precursor event to metastasis and has repeatedly been shown to be independently associated with poorer prognosis in MCC.^{29–31} In one cohort, the absence of LVI was associated with less than 1% MCC-specific mortality.³¹ Although typically correlated with larger tumor size, LVI has been

demonstrated in MCCs as small as 0.3 cm.³² The ability of MCC to spread very early may account for the unusual aggressiveness of this malignancy. The strong association of LVI with poor prognosis in several cohorts may lead to its incorporation into the next staging algorithm.

Impaired Immune Function

Not only are profoundly immunosuppressed patients at a higher risk of developing MCC, they are also more likely to die from MCC than patients with intact immune function. In an analysis of a large cohort from the SEER database, Brewer et al¹⁷ found that patients with MCC and CLL were nearly 4 times as likely to die from MCC as those without. This finding may reflect a direct negative impact of CLL on cellular immunity. However, because SEER does not capture prior treatment history, the potential effect of T-cell–sup-pressive therapies used to manage CLL could not be excluded. Analysis of a distinct cohort that captured multiple forms of immunosuppression (eg, CLL and other hematologic malignancies, HIV/ AIDS, long-term immunosuppressive medications, solid organ transplant) also found that chronic immune suppression was associated with increased MCC-specific mortality.³³ In line with this theme, a recent study showed that patients with absolute lymphocyte counts lower than 1100/mm³ at the time of initial management had significantly reduced overall survival in multivariate analysis.³⁴ These observations suggest that immunosuppressed patients with MCC should be monitored particularly closely and that medications impeding T-cell function should be avoided whenever possible in the management of MCC.

Tumor-Infiltrating Lymphocytes

Multivariate models in several cohorts have shown that tumor-infiltrating lymphocytes (TILs), specifically CD8-positive T cells, are independently associated with improved survival in MCC.^{35,36} Sihto et al³⁶ also found that MCPyV-positive MCCs had significantly greater lymphocyte infiltration than MCPyV-negative MCCs. Interestingly, among MCPyV-negative tumors, those with high T-cell infiltration also enjoyed a prognostic benefit.³⁶ These findings suggest that MCPyV-positive MCCs are generally more immunogenic, but that immunogenic tumors, irrespective of viral status, are linked to better outcomes.

Despite evidence that infiltrating T cells are associated with improved survival, evidence also shows that MCPyV-specific T cells are often dysfunctional. A recent study showed that although MCPyV-specific T cells were commonly present in the blood of patients with MCC, they persistently expressed high levels of 2 markers that indicate they were "exhausted" and not optimally functional: programmed death 1 (PD-1) and T-cell immunoglobulin and mucin domain (Tim-3).³⁷ Using immunohistochemistry, Lipson et al³⁸ found high levels of the complementary receptor to PD-1, programmed death ligand 1 (PD-L1), expressed on both TILs and MCPyV-positive MCC tumor cells. These findings suggest that although TILs may be in the right place at the right time, their capacity for tumor destruction may be limited. Therapeutic trials aimed at reversing these exhaustion phenotypes are currently underway (discussed later).

Unknown Primary

Although most MCCs arise in the skin, estimates show that as many as 19% of all MCCs³⁹ and 40% of stage IIIB MCCs⁴⁰ present with no known primary. Several studies have shown that patients with MCC with no known primary have significantly improved survival.^{40–42} A 2-year survival rate of 76.9% has been reported for patients with stage IIIB MCC without a known primary versus 36.4% for those with a primary. ⁴³ The absence of a primary lesion in the setting of nodal disease may reflect the ability of cell-mediated immunity to eliminate the primary tumor. If that is true, the impressive prognostic benefit associated with no known primary may be a function of cell-mediated containment of residual disease. Given the strength of this association across several cohorts, incorporation of the presence or absence of a primary tumor as a prognostic factor may be considered in the next MCC staging algorithm.

p63 Expression

p63 is a multifunctional transcription factor necessary for normal epithelial development.⁴⁴ p63 expression has also been implicated as a prognostic factor in several cancers, including breast cancer, squamous cell carcinoma of the head and neck, and bladder carcinoma.⁴⁴ Several studies have suggested that p63 expression is an indicator of poor prognosis in MCC.^{45–47} In a univariate analysis of localized MCCs, Asioli et al⁴⁵ reported a 20% 5-year survival rate for 21 patients with MCC with p63-positive tumors compared with 100% for 19 patients with p63-negative MCC (hazard ratio [HR], 7.26; *P*<.001). In an independent and larger cohort, Stetsenko et al⁴⁷ also found that p63 expression was significantly correlated with decreased survival, but the magnitude of the association was smaller (HR, 2.05; *P*=.02). In multivariate subgroup analysis, p63 expression did not significantly predict mortality within a given stage.⁴⁷ Currently, the additional prognostic value p63 expression adds to MCC staging or clinical management is unclear.

Toward Immune Therapy for MCC

Appropriate therapeutic options and an algorithm for MCC management are now included in the NCCN Clinical Practice Guidelines in Oncology for Merkel Cell Carcinoma (to view the most recent version of these guidelines, visit NCCN.org).⁴⁸ Although localized MCC is effectively controlled with surgery and radiation, chemotherapy for advanced disease carries significant morbidity and rarely offers durable benefit. This article focuses on emerging therapeutic approaches designed to activate tumor-specific T cells and augment cellular immunity in an effort to prevent or control advanced disease. A more comprehensive assessment of established and experimental therapies for advanced MCC was recently published by Miller et al.⁴⁹

Binding of PD-1 by its ligand PD-L1 induces T-cell exhaustion, thereby inactivating T cells that have been chronically presented with antigens they have failed to clear. Targeted inhibitors of PD-1 and PD-L1 have been shown in early-phase trials to durably shrink a variety of advanced cancers, with particularly promising results in cases with high expression of PD-L1 in the tumor.^{50,51} The observations that patients with MCC often have MCPyV-specific T cells expressing PD-1,³⁷ and that high tumoral PD-L1 expression is

Moshiri and Nghiem

often seen in MCPyV-positive MCCs,³⁸ provide a strong rationale for a trial of PD-1 pathway blockade in patients with advanced MCC.

Monoclonal antibodies targeting 4-1BB (CD137, a costimulatory receptor found on activated T cells) have been shown to increase leukocyte proliferation and reduce tumor growth in preclinical studies.⁵² Because MCPyV-specific T cells have increased expression of CD137,³⁷ MCC is an attractive target for 4-1BB agonists. A multicenter phase I trial for patients with MCC is currently underway (Clinical Trials.gov identifier: NCT01307267).

Adoptive T-cell therapy is the process of extracting T cells from patients, selecting for and expanding those of the desired antigen specificity, and then reinfusing them into the patient. The strong links between T-cell function and survival,^{17,33,35,36} and the ongoing expression of viral oncoproteins,²⁴ make adoptive T-cell therapy an attractive modality for treating MCPyV-positive MCCs. In an ongoing phase I/II trial, MCPyV-specific T cells are being used to treat patients with metastatic MCC (Clinical Trials.gov identifier: NCT01758458).

Conclusions

Before 2008, little was known regarding the precise cause of MCC, no MCC-specific diagnostic codes existed, MCC was staged along with comparatively benign skin cancers such as basal cell carcinoma, and virtually no active clinical trials were underway. Currently, 9 clinical trials are specifically recruiting patients with MCC, with several others pending (see ClinicalTrials.gov). According to PubMed, between 2000 and 2008, an average of 80 papers were published per year relating to MCC. In the years since, that number has more than doubled. This increase in clinical interest and scientific attention is no doubt partly because of the discovery of MCPyV and subsequent studies establishing the important role of the immune system in the genesis and prognosis of MCC. Although in their early stages, trials of mechanism-based therapies aimed at activating antitumor T cells have already shown promise in several malignancies, and may be particularly effective for this virus-associated cancer.

Acknowledgments

This work was funded by NCATS Grant TL1 TR000422, NIH K24-CA139052, NIH R01-CA162522, the David & Rosalind Bloom Endowment for MCC Research, the Michael Piepkorn Endowment, and the UW MCC Patient Gift Fund. Dr. Nghiem has disclosed that he is a consultant for EMD Serono, Inc.

References

- Lemos BD, Storer BE, Iyer JG, et al. Pathologic nodal evaluation improves prognostic accuracy in Merkel cell carcinoma: analysis of 5823 cases as the basis of the first consensus staging system. J Am Acad Dermatol. 2010; 63:751–761. [PubMed: 20646783]
- Lemos B, Nghiem P. Merkel cell carcinoma: more deaths but still no pathway to blame. J Invest Dermatol. 2007; 127:2100–2103. [PubMed: 17700621]
- Heath M, Jaimes N, Lemos B, et al. Clinical characteristics of Merkel cell carcinoma at diagnosis in 195 patients: the AEIOU features. J Am Acad Dermatol. 2008; 58:375–381. [PubMed: 18280333]
- 4. Feng H, Shuda M, Chang Y, Moore PS. Clonal integration of a polyomavirus in human Merkel cell carcinoma. Science. 2008; 319:1096–1100. [PubMed: 18202256]

- 6. Yiengpruksawan A, Coit DG, Thaler HT, Merkel cell carcinoma, et al. Prognosis and management. Arch Surg. 1991; 126:1514–1519. [PubMed: 1842182]
- Allen PJ, Zhang ZF, Coit DG. Surgical management of Merkel cell carcinoma. Ann Surg. 1999; 229:97–105. [PubMed: 9923806]
- Allen PJ, Bowne WB, Jaques DP, et al. Merkel cell carcinoma: prognosis and treatment of patients from a single institution. J Clin Oncol. 2005; 23:2300–2309. [PubMed: 15800320]
- 9. Clark JR, Veness MJ, Gilbert R, et al. Merkel cell carcinoma of the head and neck: is adjuvant radiotherapy necessary? Head Neck. 2007; 29:249–257. [PubMed: 17163472]
- 10. Greene, FL.; Page, DL.; Fleming, ID., et al. AJCC cancer staging manual. 6th ed. New York, NY: Springer-Verlag; 2002.
- 11. Edge, SB.; Byrd, DR.; Compton, CC., et al. AJCC Cancer Staging Manual. 7th ed. New York, NY: Springer; 2010.
- 12. Gupta SG, Wang LC, Penas PF, et al. Sentinel lymph node biopsy for evaluation and treatment of patients with Merkel cell carcinoma: rhe Dana-Farber experience and meta-analysis of the literature. Arch Dermatol. 2006; 142:685–690. [PubMed: 16785370]
- Iyer JG, Koba S, Nghiem P. Toward better management of merkel cell carcinoma using a consensus staging system, new diagnostic codes and a recently discovered virus. Actas Dermosifliogr. 2009; 100(Suppl 2):49–54.
- Popp S, Waltering S, Herbst C, et al. UV-B-type mutations and chromosomal imbalances indicate common pathways for the development of Merkel and skin squamous cell carcinomas. Int J Cancer. 2002; 99:352–360. [PubMed: 11992403]
- Boukamp P. UV-induced skin cancer: similarities—variations. J Dtsch Dermatol Ges. 2005; 3:493–503. [PubMed: 15967008]
- Ullrich SE. Mechanisms underlying UV-induced immune suppression. Mutat Res. 2005; 571:185– 205. [PubMed: 15748647]
- Brewer JD, Shanafelt TD, Otley CC, et al. Chronic lymphocytic leukemia is associated with decreased survival of patients with malignant melanoma and Merkel cell carcinoma in a SEER population-based study. J Clin Oncol. 2012; 30:843–849. [PubMed: 22331952]
- Engels EA, Frisch M, Goedert JJ, et al. Merkel cell carcinoma and HIV infection. Lancet. 2002; 359:497–498. [PubMed: 11853800]
- Hemminki K, Liu X, Ji J, et al. Kaposi sarcoma and Merkel cell carcinoma after autoimmune disease. Int J Cancer. 2012; 131:E326–E328. [PubMed: 22120659]
- Penn I, First MR. Merkel's cell carcinoma in organ recipients: report of 41 cases. Transplantation. 1999; 68:1717–1721. [PubMed: 10609948]
- 21. Rodig SJ, Cheng J, Wardzala J, et al. Improved detection suggests all Merkel cell carcinomas harbor Merkel polyomavirus. J Clin Invest. 2012; 122:4645–4653. [PubMed: 23114601]
- 22. Nicol JT, Robinot R, Carpentier A, et al. Age-specific seroprevalences of merkel cell polyomavirus, human polyomaviruses 6, 7, and 9, and trichodysplasia spinulosa-associated polyomavirus. Clin Vaccine Immunol. 2013; 20:363–368. [PubMed: 23302741]
- Martel-Jantin C, Pedergnana V, Nicol JT, et al. Merkel cell polyomavirus infection occurs during early childhood and is transmitted between siblings. J Clin Virol. 2013; 58:288–291. [PubMed: 23829968]
- DeCaprio JA, Garcea RL. A cornucopia of human polyomaviruses. Nat Rev Microbiol. 2013; 11:264–276. [PubMed: 23474680]
- 25. Houben R, Shuda M, Weinkam R, et al. Merkel cell polyomavirus-infected Merkel cell carcinoma cells require expression of viral T antigens. J Virol. 2010; 84:7064–7072. [PubMed: 20444890]
- Carter JJ, Paulson KG, Wipf GC, et al. Association of Merkel cell polyomavirus-specific antibodies with Merkel cell carcinoma. J Natl Cancer Inst. 2009; 101:1510–1522. [PubMed: 19776382]

- Paulson KG, Carter JJ, Johnson LG, et al. Antibodies to merkel cell polyomavirus T antigen oncoproteins reflect tumor burden in merkel cell carcinoma patients. Cancer Res. 2010; 70:8388– 8397. [PubMed: 20959478]
- Touze A, Le Bidre E, Laude H, et al. High levels of antibodies against merkel cell polyomavirus identify a subset of patients with merkel cell carcinoma with better clinical outcome. J Clin Oncol. 2011; 29:1612–1619. [PubMed: 21422439]
- Andea AA, Coit DG, Amin B, Busam KJ. Merkel cell carcinoma: histologic features and prognosis. Cancer. 2008; 113:2549–2558. [PubMed: 18798233]
- Ng L, Beer TW, Murray K. Vascular density has prognostic value in Merkel cell carcinoma. Am J Dermatopathol. 2008; 30:442–445. [PubMed: 18806485]
- 31. Fields RC, Busam KJ, Chou JF, et al. Five hundred patients with Merkel cell carcinoma evaluated at a single institution. Ann Surg. 2011; 254:465–473. [PubMed: 21865945]
- 32. Kukko HM, Koljonen VS, Tukiainen EJ, et al. Vascular invasion is an early event in pathogenesis of Merkel cell carcinoma. Mod Pathol. 2010; 23:1151–1156. [PubMed: 20473275]
- Paulson KG, Iyer JG, Blom A, et al. Systemic immune suppression predicts diminished Merkel cell carcinoma-specific survival independent of stage. J Invest Dermatol. 2013; 133:642–646. [PubMed: 23190897]
- Johnson ME, Zhu F, Li T, et al. Absolute lymphocyte count: a potential prognostic factor for Merkel cell carcinoma. J Am Acad Dermatol. 2014; 70:1028–1035. [PubMed: 24666998]
- Paulson KG, Iyer JG, Tegeder AR, et al. Transcriptome-wide studies of merkel cell carcinoma and validation of intratumoral CD8+ lymphocyte invasion as an independent predictor of survival. J Clin Oncol. 2011; 29:1539–1546. [PubMed: 21422430]
- Sihto H, Bohling T, Kavola H, et al. Tumor infiltrating immune cells and outcome of Merkel cell carcinoma: a population-based study. Clin Cancer Res. 2012; 18:2872–2881. [PubMed: 22467679]
- Afanasiev OK, Yelistratova L, Miller N, et al. Merkel polyomavirus-specific T cells fluctuate with Merkel cell carcinoma burden and express therapeutically targetable PD-1 and Tim-3 exhaustion markers. Clin Cancer Res. 2013; 19:5351–5360. [PubMed: 23922299]
- Lipson EJ, Vincent JG, Loyo M, et al. PD-L1 expression in the Merkel cell carcinoma microenvironment: association with inflammation, Merkel cell polyomavirus, and overall survival. Cancer Immunology Research. 2013; 1:54–63. [PubMed: 24416729]
- Veness MJ, Perera L, McCourt J, et al. Merkel cell carcinoma: improved outcome with adjuvant radiotherapy. ANZ J Surg. 2005; 75:275–281. [PubMed: 15932436]
- Foote M, Veness M, Zarate D, Poulsen M. Merkel cell carcinoma: the prognostic implications of an occult primary in stage IIIB (nodal) disease. J Am Acad Dermatol. 2012; 67:395–399. [PubMed: 22030017]
- Deneve JL, Messina JL, Marzban SS, et al. Merkel cell carcinoma of unknown primary origin. Ann Surg Oncol. 2012; 19:2360–2366. [PubMed: 22271206]
- 42. Chen KT, Papavasiliou P, Edwards K, et al. A better prognosis for Merkel cell carcinoma of unknown primary origin. Am J Surg. 2013; 206:752–757. [PubMed: 23835211]
- 43. Tarantola TI, Vallow LA, Halyard MY, et al. Unknown primary Merkel cell carcinoma: 23 new cases and a review. J Am Acad Dermatol. 2013; 68:433–440. [PubMed: 23182060]
- Yao JY, Chen JK. Roles of p63 in epidermal development and tumorigenesis. Biomed J. 2012; 35:457–463. [PubMed: 23442358]
- 45. Asioli S, Righi A, de Biase D, et al. Expression of p63 is the sole independent marker of aggressiveness in localised (stage I-II) Merkel cell carcinomas. Mod Pathol. 2011; 24:1451–1461. [PubMed: 21765392]
- Hall BJ, Pincus LB, Yu SS, et al. Immunohistochemical prognostication of Merkel cell carcinoma: p63 expression but not polyomavirus status correlates with outcome. J Cutan Pathol. 2012; 39:911–917. [PubMed: 22882157]
- Stetsenko GY, Malekirad J, Paulson KG, et al. p63 Expression in Merkel cell carcinoma predicts poorer survival yet may have limited clinical utility. Am J Clin Pathol. 2013; 140:838–844. [PubMed: 24225752]
- Bichakjian CK, Olencki T, Alam M, et al. NCCN Clinical Practice Guidelines in Oncology: Merkel Cell Carcinoma. Version 1. 2014 Available at: NCCN.org.

- Miller NJ, Bhatia S, Parvathaneni U, et al. Emerging and mechanism-based therapies for recurrent or metastatic Merkel cell carcinoma. Curr Treat Options Oncol. 2013; 14:249–263. [PubMed: 23436166]
- 50. Topalian SL, Hodi FS, Brahmer JR, et al. Safety, activity, and immune correlates of anti-PD-1 antibody in cancer. N Engl J Med. 2012; 366:2443–2454. [PubMed: 22658127]
- 51. Brahmer JR, Tykodi SS, Chow LQ, et al. Safety and activity of anti-PD-L1 antibody in patients with advanced cancer. N Engl J Med. 2012; 366:2455–65. [PubMed: 22658128]
- Fisher TS, Kamperschroer C, Oliphant T, et al. Targeting of 4-1BB by monoclonal antibody PF-05082566 enhances T-cell function and promotes anti-tumor activity. Cancer Immunol Immunother. 2012; 61:1721–1733. [PubMed: 22406983]

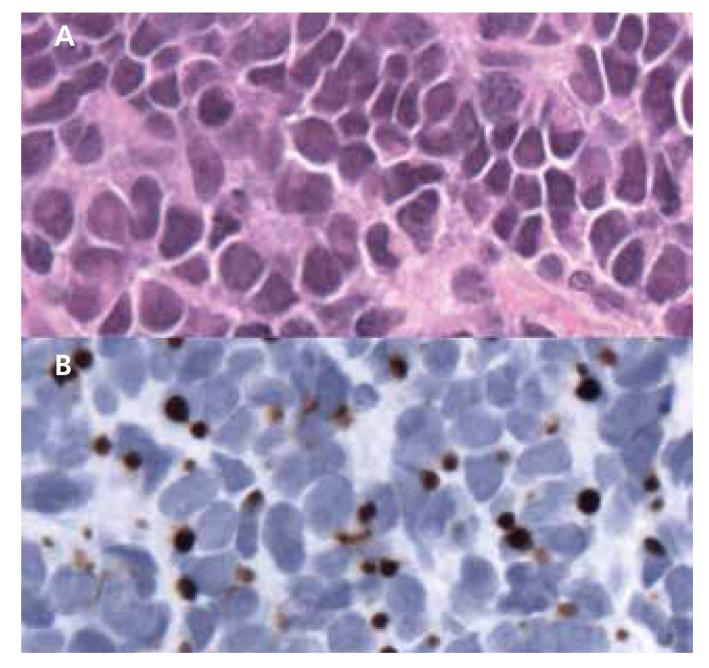

Figure 1. Light microscopy of Merkel cell carcinoma (MCC; original magnification ×400) (A) Hematoxylin and eosin staining shows characteristic features of MCC, including densely packed cells with heterogeneity in nuclear size, nuclear molding, and sparse cytoplasm. (B) Immunohistochemistry with anti–cytokeratin 20 (CK20) is classically positive in MCC. This section highlights the typical perinuclear dot-like pattern of the stain.

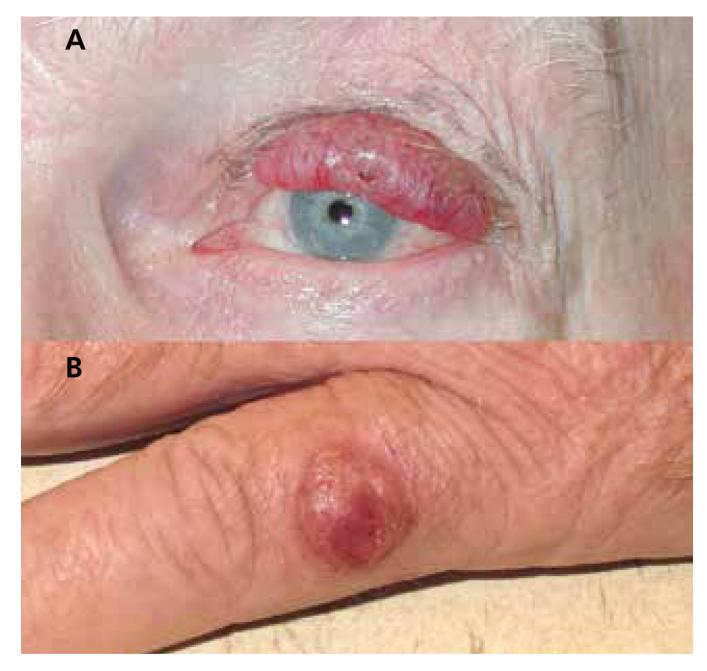

Figure 2. Two characteristic Merkel cell carcinoma (MCC) primary lesions

(A) Primary MCC on the left upper eyelid of an 85-year-old man with chronic lymphocytic leukemia that highlights the typical red-purple color and location on sun-exposed skin. This lesion was originally presumed to be a chalazion, and was biopsied after it failed to respond to antibiotics. (B) Primary MCC on the left small finger of a 70-year-old man. Characteristically, both of these lesions were nontender and nonpruritic.

_
_
_
_
_
U .
-
-
~
-
<u> </u>
_
-
Author
_
\mathbf{O}
\mathbf{U}
_
•
_
~
~
01
-
_
_
-
<u> </u>
10
0)
uscri
0
1
\mathbf{n}
_

Table 1

Moshiri and Nghiem

MCC Staging Systems

Study (Year)	Cohort Size	Stage I	Stage II	Stage III	Stage IV
Previous Staging Systems					
Yiengpruksawan et al, ⁶ 1991	70	Local	Nodal	Metastatic	-
Allen et $al,^7 1999$	190	IA: Local <2 cm	Nodal	Metastatic	-
		IB: Local 2 cm			
AJCC 6th Edition, ¹⁰ 2002	0 MCCs (based on other skin cancers)	Local 2 cm	Local >2 cm	Nodal or local with extradermal deep invasion	Metastatic
Allen et al, ⁸ 2005	251	Local <2 cm	Local 2 cm	Nodal	Metastatic
Clark et al, ⁹ 2007	110	Local 1 cm	IIA: Local 1 cm and 2 positive regional nodes IIB: Local >1 cm	>2 positive nodes	Metastatic
Current Staging System					
AJCC 7th Edition, ¹¹ 2010	5823	 IA: Local 2 cm, pathologic nodal evaluation^d IB: Local 2 cm, clinical nodal evaluation^b 	IIA: Local >2 cm, pathologic nodal evaluation ^a IIB: Local >2 cm, clinical nodal evaluation ^b	IIIA: Microscopic nodal ^c IIIB: Macroscopic nodal ^d	Metastatic
Abbreviation: MCC, Merkel cell carcinoma.	ll carcinoma.				
^a Pathologic nodal evaluation in	nplies tissue was evaluated	a Pathologic nodal evaluation implies tissue was evaluated under a microscope for nodal metastasis.			
$b_{\text{Clinical nodal evaluation inclu}}$	ides palpation and/or radiog	b Clinical nodal evaluation includes palpation and/or radiographic imaging (eg, CT or PET).			

J Natl Compr Canc Netw. Author manuscript; available in PMC 2015 September 01.

 ^{d}M acroscopic nodal disease constitutes clinically evident MCC that was either palpable or radiographically apparent.

 $^{\rm C}$ Microscopic nodal disease constitutes tumor cells found on pathologic evaluation only.

Table 2

ICD-9 and ICD-10 Codes for Merkel Cell Carcinoma

ICD-9 Code	Description	ICD-10 Code	Further specification
209.3	MCC	C4A	
209.31	MCC of the face	C4A.0	Lip
		C4A.1	Eyelid (including canthus)
		C4A.10	Eyelid, unspecified
		C4A.11	Eyelid, right
		C4A.12	Eyelid, left
		C4A.2	Ear (and external auricular canal)
		C4A.20	Ear, unspecified
		C4A.21	Ear, right
		C4A.22	Ear, left
		C4A.3	Other and unspecified parts of face Face, unspecified
		C4A.30	Nose
		C4A.31	Face, other part
		C4A.39	
209.32	MCC of the scalp and neck	C4A.4	
209.33	MCC of the upper limb	C4A.6	Upper limb (including shoulder)
		C4A.60	Upper limb, unspecified
		C4A.61	Upper limb, right
		C4A.62	Upper limb, left
209.34	MCC of the lower limb	C4A.7	Lower limb (including hip)
		C4A.70	Lower limb, unspecified
		C4A.71	Lower limb, right
		C4A.72	Lower limb, left
209.35	MCC of the trunk	C4A.5	
		C4A.51	Anal or perianal skin
		C4A.52	Skin of breast
		C4A.59	Trunk, other part
209.36	MCC of the other sites	C4A.8	Overlapping sites (eg, junction of neck and trunk, junction of abdomen and lower limb)
		C4A.9	unspecified site
209.75	Secondary MCC (refers to MCC presenting in nodal or visceral sites without a known primary)	C7B.1	
V10.91	Personal history of malignant neuroendocrine tumor	Z85.821	History of MCC of the skin

Abbreviation: MCC, Merkel cell carcinoma.

Table 3

MCC Prognostic Factors

Prognostic Factor	Description	Potential Impact on Prognosis
MCPyV VP1 serology	Antibodies against MCPyV capsid protein VP1; not specific to MCC	High titer is positive
MCPyV oncoprotein serology	Antibodies against MCPyV small and large T antigens; specific to MCC	Titer tracks with disease burden
LV I	Tumor cells found within lymphatic and/or blood vessels	Negative
Impaired immune function	Profoundly deficient cellular immunity, usually secondary to hematologic malignancy, HIV/AIDS, or medication	Negative
TILs	Lymphocytes found between tumor cells (stromal invasion does not count)	Positive
Unknown primary	Extracutaneous MCC without a primary tumor	Positive
p63 expression	Multifunctional transcription factor	Negative/unclear

Abbreviations: LVI, lymphovascular invasion; MCC, Merkel cell carcinoma; MCPyV, Merkel cell polyomavirus; TILs, tumor-infiltrating lymphocytes.